

Immunopathologia Persa

DOI:10.34172/ipp.2022.17218

Expression of S100 and CD34 markers can predict post-varicocelectomy success; a quasi-experimental trial



Original

http www.immunopathol.com

Rohollah Valizadeh¹⁰, Saman Farshid^{2*10}, Ata Abbasi Eslamloo³¹⁰, Behzad Abyar²

¹Student Research Committee, Epidemiology Department, School of Public Health, Iran University of Medical Sciences, Tehran, Iran ²Clinical Research Development Unit of Imam Khomeini Hospital, Urmia University of Medical Sciences, Urmia, Iran ³Department of Pathology, School of Medicine, Imam Khomeini Hospital, Urmia University of Medical Sciences, Urmia, Iran

***Correspondence to** Saman Farshid, Email: samanf63@gmail.com, farshid.s@umsu.ac.ir

Received 17 Aug. 2020 **Accepted** 29 Nov. 2020 **Published online** 25 Dec. 2020

Keywords: Varicocele, Spermatic vein, Immunohistochemistry

At

Introduction: Varicocele is a dilatation of the pampiniform venous plexus and the internal spermatic vein. Varicocele is the most modifiable common cause of infertility in men with a general prevalence ranging from 15% to 45%.

Objectives: This study aimed to determine the expression of \$100 and CD34 markers in the spermatic vein in patients undergoing.

Patients and Methods: This quasi-experimental (before-after) study was performed on 30 patients undergoing varicocelectomy surgery referred to a tertiary care medical center in Urmia. The expression of \$100 and CD34 markers in spermatic veins were examined after surgery. According to the definition of the World Health Organization (WHO), we arranged the data of semen analysis to normal and abnormal. Data collecting forms were collected and analyzed using SPSS version 18 software.

Results: The mean age of patients was 27.66 ± 6.94 years. Regarding the S100 factor, 48.3% of patients were positive and 51.7% were negative. Regarding CD34 factor, 79.3% of patients were positive and 20.7% were negative. There was no significant correlation between count, morphology, and motility variables before and after varicoccele surgery with expression of the S100 and CD34 markers in spermatic vein wall. There was a statistical relationship between S100 and motility before surgery showing the high normal motility in patients who have S100. Regarding improvement, two patients (6.9%) in count, one patient (3.49%) in motility, five patients (17.2%) in morphology, seven patients (24.1%) in count and motility, four patients (13.8%) in count and morphology, five patients (17.2%) in motility and morphology and two patients (6.9%) in all factors had improvement.

Conclusion: In this study we found, varicocelectomy leads to improvement in count, morphology, and motility variables. In high grade varicocele, S100 and CD34 markers are damaged. According to the WHO definition, varicocelectomy can increase the value of count, motility and morphology parameters. It is recommended that a large randomized control trial and cohort study be conducted on S100 and CD34 markers to understand the relation between spermatic vein structural changes and semen analysis disorders.

Trial Registration: The trial was registered in Iranian Registry of Clinical Trials (identifier: IRCT20180625040232N1, https://en.irct.ir/trial/32142).

Citation: Valizadeh R, Farshid S, Abbasi Eslamloo A, Abyar B. Expression of S100

and CD34 markers can predict postvaricocelectomy success; a quasi-experimental trial. Immunopathol Persa. 2022;8(2):e17218. DOI:10.34172/ ipp.2022.17218.



Introduction

Varicocele is an abnormal dilatation and enlargement of the pampiniform plexus of testicular veins within the spermatic vein (1,2). It is the most modifiable common cause of infertility in men, with a prevalence ranging from 15% to 45% of the male population. The age-specific prevalence of varicocele for prepuberty, adolescence, and after 15 years of old is 1%, 2-16% and 20%, respectively (3). Approximately, 90% of the varicocele is on the left side, bilateral in 30%-50%, and uncommon in the isolated right side (3-5). The main diagnosis of varicocele has been based on clinical examinations, therefore the diagnosis of moderate to severe varicocele (grade II and

Key point

In a quasi-experimental (before-after) study on 30 patients undergoing varicocelectomy surgery referred to a tertiary care medical center in Urmia, we found, varicocelectomy leads to improvement in count, morphology, and motility variables.

III) can easily be made by ordinary physical examinations (6, 7).

The most common disorder of sperm parameters in patients with varicocele is reduced sperm motility, which occurs in 90% of cases, followed by a decrease in the number of sperm. However, there is more than 20 million per ml in up to 20%

Copyright © 2022 The Author(s); Published by Nickan Research Institute. This is an open-access article distributed under the terms of the Creative Commons Attribution License (http://creativecommons.org/licenses/by/4.0), which permits unrestricted use, distribution, and reproduction in any medium, provided the original work is properly cited.

Valizadeh et al

of sperm counts. Morphological disorders may appear as the sole sperm abnormality (8). The most common indication of varicocele surgery is male infertility (9). Venous endothelial, muscular, and nervous tissues are important factors in preventing blood reflux facilitating the varicocele. The S100 and NF-200 factors are used to examine vascular nerves, while the CD31 is used for examining vascular endothelial tissue. The use of IHC staining (imunohistochemistry) for the presence of the S100, NF200, CD31 and CD34 factors in the vein wall can indicate endothelial and vascular changes in the vascular wall (10). In a study by Sobhy et al, a significant correlation has been shown between histopathological and immunological changes in the spermatic venous wall and changes of the NF-200 and CD31 factors with varicocele progression (11).

Objectives

Considering the lower costs of S100 and CD34 IHC in comparison with NF200 and CD31 respectively, we employed these factors to study changes in endothelial and nervous tissues inside the spermatic vein walls of patients with varicocele before and after varicocelectomy, investigating their potential role as predictors of improvement in semen analysis indexes.

Patients and Methods Study design and patients

This quasi-experimental study was conducted on patients with high-grade varicocele accompanied with impaired semen analysis, infertility or refractory scrotal pain in a tertiary care medical center in Urmia. Thirty patients who were candidates for varicocele surgeries were selected and written informed consents were obtained. The data were collected in the two phases (before and after the intervention).

Semen analysis and abstinence period

Before surgery all patients had semen analysis tests done with consideration of standards of the World Health Organization (WHO) semen analysis criteria (12) (semen samples were given with an abstinence period of 2-7 days, and all of the semen samples were analyzed by computerassisted sperm analysis (CASA) in a single laboratory) (13).

Inclusion and exclusion criteria

Inclusion criteria included age between 18 to 60 years, of American Society of Anesthesiologists (ASA) physical status of class I or II, and having no congenital genitourinary problems. Exclusion criteria were ASA> II, having emergency surgery, or congenital genitourinary problems.

Surgical technique

After induction of general or spinal anesthesia in supine

position, a 2 cm horizontal incision was made inferior and medial to anterior superior iliac crest. Peritoneum was swept medially; after dissecting the fascia and muscle layers, spermatic vein(s) were observed. Tedious dissection of spermatic vein was done. Finally, the vein was ligated with 3-0 silk at two ends, and after ligation, a small piece of vein was cut off for pathologic examination. All surgical procedures were performed by a single surgeon.

Laboratory

After fixation, thin sections with a thickness of 5 μ m from the block were prepared and IHC staining for S100 and CD34 markers was performed. Staining of these factors in the vessel walls was considered as a positive reaction. No staining in four high power fields was considered negative IHC for S100 Marker and CD34.

Semen analysis improvement criteria

According to meta-analysis performed by Agarwal et al to evaluate semen analysis improvement, sperm concentration rising $\geq 9.71 \times 10^6$ /mL, motility rising $\geq 9.92\%$ and sperm morphology rising $\geq 3.16\%$ was considered an improvement.

Primary outcome

Primary outcome was the relationship between the changes of semen analysis parameters with the expression of \$100 and CD34 markers before and after varicocele surgery.

Statistical analysis

The results of the study were analyzed with SPSS version 18. Chi-square test and paired *t* test were used for qualitative and quantitative variables respectively. The significance level is considered less than 0.05. All data are presented as a mean \pm standard deviation.

Results

In this study, 29 patients were selected. The mean age was 27.66 ± 6.94 years. The mean abstinence period was 4 ± 1.18 days (ranging from 3 to 6 days). Mean spermatic counts before and after surgery were 58.65 ± 48.52 and 74.57 ± 53.15 million per ml, respectively. The mean motility was $44.62\pm18.58\%$ and $57.56\pm19.76\%$, respectively. The mean abnormal morphology before and after surgery were $53.75\pm23.08\%$ and $44.66\pm22.03\%$, respectively (Table 1, Figure 1).

Eleven patients (37.9%) had grade II and 18 patients (62.1%) grade III varicocele. (Table 2) The frequency of S100 and CD34 negatives in varicocele in patients with grade III was higher than patients with grade II (Table 3, Figure 2A-2D). Regarding the improvement status, two patients (6.9%) in count, one patient (49.3%) in motility, five patients (17.2%) in morphology, seven patients (24.1%) in count and motility, four patients (13.8%) in count and morphology, five patients (17.2%) in motility and morphology, and two patients (6.9%) had a significant

Table 1. Abstinence period and seme	en analysis parameters	(before and after surgery)
-------------------------------------	------------------------	----------------------------

Variable		Mean	SD	Minimum	Maximum	<i>P</i> value
	Before	2.6	1.01	1.7	3.6	0.094
Semen volume (mL)	After	2.5	1.42	1.8	3.8	0.094
Count (million/mL)	Before	58.65	48.52	6.00	184.00	0.072
	After	74.53	77.15	5.00	382.00	0.072
M-+11+ (0/)	Before	44.62	18.58	13.00	80.00	0.001
Motility (%)	After	57.56	19.76	18.00	100.00	0.001
Abnormal morphology (%)	Before	53.75	23.08	22.00	97.10	0.013
	After	44.66	22.03	12.00	90.00	0.013

improvement in all factors (Table 4, Figure 3).

According to the definition of WHO, we arranged the data of semen analysis to normal and abnormal (16). In this regard, we can find visually and numerically difference between before and after parameters (Table 5). Additionally, there was a statistical relationship between S100 and motility before surgery in patients studied in the study showing the high normal motility in patients who have \$100. The frequencies of \$100 and CD35 in semen factors before and after surgery were assessed as well (Tables 6 and 7). Table 8 presents the frequency of improvement in semen factors by CD34 and S100 after surgery in patients studied in the study. Regarding improvement, two patients (6.9%) in count, one patient (3.49%) in motility, five patients (17.2%) in morphology, seven patients (24.1%) in count and motility, four patients (13.8%) in count and morphology, five patients (17.2%) in motility and morphology and two patients (6.9%) in all factors had improvement (Table 8).

Discussion

Varicocele is an abnormal dilatation and enlargement of the pampiniform plexus of testicular veins within the spermatic veins and is the most modifiable common cause of infertility in men, with a general prevalence ranging from 15% to 45% of the male population (1-3). One of the reasons for varicocele development is a disruption of the antireflux mechanism of vessel walls, which is related to the nature of the smooth muscles of the vessel walls and its density between the adventitia and media layers. The reduction in number of vasa vasorum in vein walls has been related to the atrophy of smooth muscles of venous walls thus loss of the contractile force of the vessel. NF200 factor CD34 has been used in the assessment of presence of the vasa nervosa and endothelial changes accordingly. We used S100 instead of NF200 and CD34 instead of

Table 2. Frequency of varicocele grade in patients studied in the study

Variable		Frequency (n)	Percent
Grade	Grade II	11	27.9
	Grade III	18	62.1

 Table 3. Frequency of \$100 and CD34 by varicocele grade in patients studied in the study

Variable		Grade II	Grade III	Statistics
S100	Negative	5	10	χ ² =0.279
	Positive	6	8	P = 0.442
CD34	Negative	2	4	χ ² =0.068
	Positive	9	14	P = 0.592

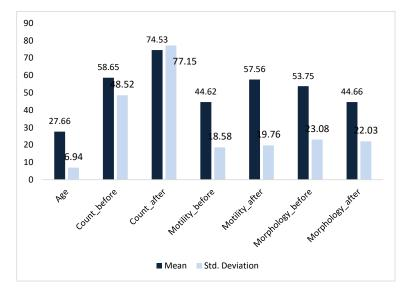

Figure 1. Abstinence period and semen analysis parameters before and after surgery.

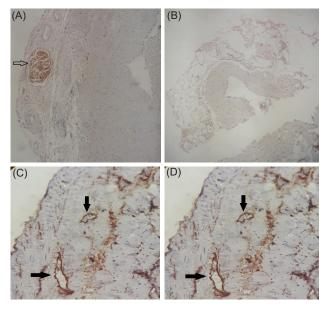

Figure 2. (A) Sections of spermatic venous wall showing focal S100 staining demonstrating nerve bundles (arrow) (IHC, 20×). (B) Spermatic venous wall with no evidence/decreased of S100 staining (IHC, 10×). (C) CD34 staining of venous wall demonstrating small vasculatures (arrows) (IHC, 20×). (D) Venous wall with negative CD34 staining for microvaculature. Endothelial lining of the large vein (arrows) is stained by CD34 and considered as internal positive control measure (IHC, 20×)

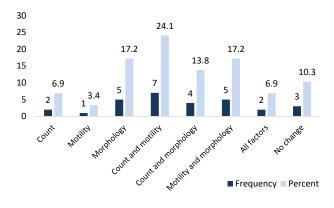

Figure 3. The frequency distribution of improvement in patients with varicocele.

Table 4. The frequency distribution of improvement according to improvement Values; sperm concentration rising $\ge 9.71 \times 10^6$ /mL, motility rising $\ge 9.92\%$ and sperm morphology rising $\ge 3.16\%$ considered improvement

/ariable	Frequency (n)	Percent
mprovement		
Count	2 cases	6.9
Motility	1 case	3.4
Morphology	5 cases	17.2
Count & motility	7 cases	24.1
Count & morphology	4cases	13.8
Motility & morphology	5 cases	17.2
All factors	2 cases	6.9
None	3 cases	10.3
Total	29	100

Table 5. The frequency distribution of abnormal and normal value of study
parameters (count > 39×106/mL, motility > 40% and morphology > 30%
considered as normal)

Variable		Frequency	Percent
	Abnormal	5	17.2
Morphology before surgery	Normal	24	82.8
Morphology after surgery	Abnormal	10	34.5
	Normal	19	65.5
Motility before surgery	Abnormal	12	41.4
	Normal	17	58.6
Motility often surgery	Abnormal	5	17.2
Motility after surgery	Normal	24	82.8
Count before surgery	Abnormal	13	44.8
Count before surgery	Normal	16	55.2
Count after surgery	Abnormal	10	34.5
Count after surgery	Normal	19	65.5

CD31 as cost benefit equivalents (14).

In this study, the mean age of patients was 27.66 ± 6.94 years. 14 patients (48.3%) were single and 15 patients (51.7%) were married. Sobhy et al in 2011 found vasa vasorum and nerve fibers to be decreased in the wall of spermatic veins in grades I and II varicocele cases and minimal to absent in grade III cases with the help of immunostaining for CD31 and NF-200 (11).

In the present study, staining was positive in 48.3% of cases for the S100 marker 79.3% for the CD34 marker. Some studies have shown a relationship between time and severity of the varicocele with the loss of smooth muscle of spermatic vein (15). Additionally, we sought to link the absence or existence of semen analysis factors improvement with the absence of CD34 and S100 factors in vein wall. Almost all patients (except three patients) experienced improvement in one of the count, morphology, or motility variables. It should be noted that the S100A12 marker is a family of S100 multigens (16) and it may be considered as a potential inflammatory marker in the serum (17).

A meta-analysis performed by Agarwal et al to evaluate infertile men with palpable varicoccele after surgical varicoccelectomy (high ligation or inguinal microsurgery) demonstrated that the sperm concentration significantly increased by 9.71×10^6 /mL, motility increased by 9.92%and sperm morphology increased by 3.16% (17). In our study, the mean count improvement was 16×10^6 /mL, morphology improvement was 9%, motility improvement was 13% showing acceptable improvement after varicoccele surgery.

In a study conducted by Grasso et al, in 2014, 74 patients with left varicocele were selected. The mean sperm motility before surgery was 13.7% and after surgery was 17.6% (P<0.001). The mean normal sperm morphology before surgery was 6.7% and after surgery was 15.2%. The results showed that surgical treatment of high-grade varicoceles results in improvement of sperm parameters and fertility (18). Motility changes were consistent with

Table 6. Frequency of \$100 and semen factors before and after surgery in patients studied in the study

Variable		5	5100	2	
variable		Positive	Negative	χ^2 Fisher	P value
Motility before surgery	Abnormal	3	9	4.441	0.041
Motility before surgery	Normal	11	6	4.441	0.041
A 4 - 4:124	Abnormal	2	3	0.1((0.535
Motility after surgery	Normal	12	12	0.166	
	Abnormal	2	3	0.1((0.525
Morphology before surgery	Normal	12	12	0.166	0.535
	Abnormal	4	6	0.410	0.400
Morphology after surgery	Normal	10	9	0.419	0.400
Count hafana annaan	Abnormal	7	6	0.202	o 40 4
Count before surgery	Normal	7	9	0.293	0.434
Count offer announce	Abnormal	6	4	0.940	0.200
Count after surgery	Normal	8	11	0.840	0.300

our study, which is changed from 44.62% to 56.57% in our study, but did not correlate with our study in terms of post-operative morphology changes, which could be due to the small sample size of our study. Besides, in a study by Sohrabi et al in 2014 on varicocele patients and its effect on sperm parameters, all post-operative sperm parameters were better, in such a way that the mean semen volume, mean sperm count, and sperm motility increased (11).

 Table 7. Frequency of CD34 and semen factors before and after surgery in patients studied in the study

Variable		CI	CD34		
variable		Positive	Negative	P value	
	Abnormal	9	3	0.487	
Motility before surgery	Normal	14	3	0.487	
A 4 - 41114 44 - 14 - 14 - 14 - 14 -	Abnormal	4	1	0.731	
Motility after surgery	Normal	19	5	0.731	
	Abnormal	4	1	0.731	
Morphology before surgery	Normal	19	5	0./31	
	Abnormal	8	2	0.660	
Morphology after surgery	Normal	15	4	0.669	
Court bofore company	Abnormal	2	11	0.435	
Count before surgery	Normal	4	12	0.435	
Count offer surgery	Abnormal	1	9	0.302	
Count after surgery	Normal	5	14	0.302	

Table 8. Frequency of improvement in semen factors by CD34 and S100 after surgery in patients studied in the study

Improvement in	No. of	No. of \$100		CD34		
Improvement in	patients	Negative	Positive	Negative	Positive	
Count	2	1	1	0	2	
Motility	1	1	0	0	1	
Morphology	5	2	3	0	5	
Count and motility	7	4	3	2	5	
Count and morphology	4	1	3	1	3	
Motility and morphology	5	4	1	3	2	
All factors	2	2	0	0	2	
No change	3	0	3	0	3	
Total	29	15	14	6	23	

These results were consistent with the results of our study.

The authors believe that some markers can predict the improvement of semen factors because tissue injury following varicocelectomy can change the level of CD34 and S100. In this regard, immunohistochemistry as an integral component for analysis of tissue status can be applied, and six markers are useful for this target including desmin, epithelial membrane antigen (EMA), CD34, keratin cocktail AE1/AE3, alpha smooth muscle actin and S100 protein. In addition, these markers frequently are used in differential diagnoses of fibroblastic, myoid, and nerve sheath, and perineurial cell tumors, synovial and epithelioid sarcoma, and others (19-21).

Conclusion

Given that the absence of \$100 and CD34 are more prominent in patients with varicocele grade III than grade II, it can be predicted that there is a relationship between spermatic vein wall disturbances and varicocele grade. In patients with the absence of these factors in the spermatic vein wall, pre-operative semen analysis was impaired compared to those with positive factors in the vein wall. Although the association was found between the existence of S100 and recovery of motility three months after surgery, no relationship between existence of these markers and recovery of other semen analysis parameters was detected, which could be due to low sample of patients included in the study. However, according to relation between absence of these markers and severity of semen analysis before surgery and relation between existence of S100 in vein wall and recovery sperm motility three months after surgery further investigation was suggested to be done for better evaluation of vein wall factors importance as a prognostic factor of semen analysis recovery after surgery.

Limitations of the study

One of the important limitations of this study was the low sample size, which makes it difficult to decide on a clinical finding. Another limitation of this study was the lack of a control group to compare with normal vein walls.

Valizadeh et al

Suggestions

It is recommended that studies with larger sample size be conducted in the form of cohort design or clinical trials for a more accurate and precise examination of the S100 and CD34 markers.

Acknowledgements

This article was extracted from the residential thesis of urology with code 96-09-63-3029. In this way, the authors would like to thank the deputy of the research of Urmia University of Medical Sciences who sponsored this thesis.

Availability of data and materials

All data generated or analyzed during this study are included in this published article.

Authors' contribution

FS, AB and VR participated in research design, the writing of the paper and the performance of the research. VR analyzed the data. AA and AB contributed to the study design, preparation of the manuscript and final revision. AB; consultant of study. All authors read and approved the paper.

Conflicts of interest

There is no conflict of interest in this study.

Ethical issues

The research followed the tenets of the Declaration of Helsinki. Written informed consent was obtained. Patients were free to leave the study at any time and the research was approved by the ethical committee of Urmia University of Medical Sciences (IR. umsu.rec.1396.212) as a urology residential thesis of Behzad Abyar (Thesis#96-09-63-3029. Before conducting the investigation, the study was registered in Iranian registry of clinical trials (identifier: IRCT20180625040232N1, https://en.irct.ir/trial/32142). Additionally, ethical issues (including plagiarism, data fabrication, double publication) have been completely observed by the authors.

Funding/Support

The authors would like to thank the vice chancellor of deputy research of this university for financial support and the patients participating in this study (Grant #2198).

References

- Evers JH, Collins J, Clarke J. Surgery or embolization for varicocelles in sub fertile men. Cochrane Database Syst Rev 2012;21:342-7. doi: 10.1002/14651858.CD000479.
- Zorba UO, Sanli OM, Tezer M, Erdemir F, Shavakhabov S, Kadioqlu A. Effect of infertility duration on postvaricocelectomy sperm counts and pregnancy rates. Urology. 2009;73:767-71. doi: 10.1016/j.urology.2008.06.014.
- 3. Vujkovic M, de Vries JH, Dohle GR, Bonsel GJ, Lindemans J, Macklon NS, et al. Associations between dietary patterns and semen quality in men undergoing IVF/ICSI treatment. Hum Reprod. 2009;24:1304-12. doi: 10.1093/humrep/dep024.
- Mancini A, Festa R, Silvestrini A, Nicolotti N, Di Donna V, La Torre G, et al. Hormonal regulation of total antioxidant capacity in seminal plasma. J Androl. 2009;30:534-40. doi: 10.2164/ jandrol.108.006148.
- Mostafa T, Anis T, Imam H, El-Nashar AR, Osman IA. Seminal reactive oxygen species-antioxidant relationship in fertile males with and without varicocele. Andrologia. 2010;41:125-9. doi:

10.1111/j.1439-0272.2008.00900.x.

- Baazeem A, Boman JM, Libman J, Jarvi K, Zini A. Microsurgical varicocelectomy for infertile men with oligospermia: differential effect of bilateral and unilateral varicocele on pregnancy outcomes. BJU Int. 2009;104:524-8. doi: 10.1111/j.1464-410X.2009.08431.x.
- Acar H, Kilinc M, Guven S, Yurdakul T, Celik R. Comparison of semen profile and frequency of chromosome aneuploidies in sperm nuclei of patients with varicocelle before and after varicocellectomy. Andrologia 2012;41:157-62. doi: 10.1111/j.1439-0272.2008.00907.x.
- 8. Biyani CS, Cartledge J, Janetschek G. Varicocele. BMJ Clin Evid. 2009;2009:1806.
- 9. Rajfer J, Handelsman DJ, Swerdloff RS, Hurwitz R, Kaplan H, Vandergast T, et al. Hormonal therapy of cryptorchidism. New Engl J Med. 1986;314:466-70.
- Duraiyan J, Govindarajan R, Kaliyappan K, Palanisamy M. Applications of immunohistochemistry. J Pharm Bioallied Sci. 2012;4:S307-9. doi: 10.4103/0975-7406.100281.
- 11. Sobhy N, El-Mulla K, Elmessiry M, El-Gendi S. Histopathological and immunohistochemical study of the wall of spermatic veins and its potential role in the development of varicocele testis. Alexandria J Med. 2011;47:209-15. doi: 10.1016/j. ajme.2011.07.002
- World Health organization. WHO laboratory manual for the examination and processing of human semen. 5th ed. Geneva: WHO Press; 2010
- Amann RP, Waberski D. Computer-assisted sperm analysis (CASA): capabilities and potential developments. Theriogenology. 2014;81:5-17. doi: 10.1016/j.theriogenology.2013.09.004.
- 14. Cooper TG, Noonan E, Von Eckardstein S, Auger J, Baker HW, Behre HM, et al. World Health Organization reference values for human semen characteristics. Human Reprod Update. 2010;16:231-45.
- 15. Tilki D, Kilic E, Tauber R, Pfeiffer D, Stief CG, Tauber R, et al. The complex structure of the smooth muscle layer of spermatic veins and its potential role in the development of varicocele testis. european urology. 2007;51:1402-10. doi: 10.1016/j. eururo.2006.11.010.
- Isoyama N, Leurs P, Qureshi AR, Bruchfeld A, Anderstam B, Heimburger O, et al. Plasma S100A12 and soluble receptor of advanced glycation end product levels and mortality in chronic kidney disease Stage 5 patients. Nephrol Dial Transplant. 2014;30:84-91. doi: 10.1093/ndt/gfu259.
- Agarwal A, Deepinder F, Cocuzza M, Agarwal R, Short RA, Sabanegh E, et al. Efficacy of varicocelectomy in improving semen parameters: new meta-analytical approach. Urology. 2007;70:532-8. doi: 10.1016/j.urology.2007.04.011.
- Grasso M, Lania C, Blanco S, Confalonieri S, Grasso AA. Efficacy of spermatic vein ligation in patients affected by high grade left varicocele. Int Braz J Urol. 2014;40:62-66. doi: 10.1590/S1677-5538.IBJU.2014.01.09.
- Miettinen M. Immunohistochemistry of soft tissue tumoursreview with emphasis on 10 markers. Histopathology. 2014;64:101-18. doi: 10.1111/his.12298.
- 20. Al-Daraji W, Husain E, Zelger BG, Zelger B. A practical and comprehensive immunohistochemical approach to the diagnosis of superficial soft tissue tumors. Int J Clin Exp Pathol. 2009;2:119-31.
- Suurmeijer AJH, Dickson BC, Swanson D, Zhang L, Sung YS, Cotzia P, et al. A novel group of spindle cell tumors defined by S100 and CD34 co-expression shows recurrent fusions involving RAF1, BRAF, and NTRK1/2 genes. Genes Chromosomes Cancer. 2018;57:611-21. doi: 10.1002/gcc.22671.